

Case Report

2011; 8(7):635-639

Multiple Aspergillus Cerebellar Abscesses in a Middle-Aged Female: Case Report and Literature Review

Sheng Chen¹, Jia-Li Pu², Jun Yu^{1*}[™] and Jian-Min Zhang^{1*}[™]

1. Department of Neurosurgery, Second Affiliated Hospital, School of Medicine, Zhejiang University, Hangzhou, Zhejiang, China

2. Department of Neurology, Second Affiliated Hospital, School of Medicine, Zhejiang University, Hangzhou, Zhejiang, China

* Jun Yu and Jian-Min Zhang contributed equally to this paper.

Corresponding author: Jun Yu, M.D. and Jian-Min Zhang, M.D., Address: 88 Jie-Fang Road, Hangzhou, 310009, Zhejiang Province, China. Tel & Fax: +86-571-87784715; E-mail: airforce78@163.com and zjm135@vip.sina.com

© Ivyspring International Publisher. This is an open-access article distributed under the terms of the Creative Commons License (http://creativecommons.org/ licenses/by-nc-nd/3.0/). Reproduction is permitted for personal, noncommercial use, provided that the article is in whole, unmodified, and properly cited.

Received: 2011.07.30; Accepted: 2011.09.27; Published: 2011.10.14

Abstract

Aspergillus abscesses in the cerebellum are extremely rare, and most cases are solitary. Here, we report the first case of multiple Aspergillus cerebellar abscesses in a 46-year-old female after one mastoidectomy, two craniectomies, and extended use of antibiotics. The possible pathogenesis of this unusual event is discussed. Good outcome was achieved by treatment with a combination of neurosurgical resection and voriconazole (VRC) administration, which we suggest is a potential management plan.

Key words: Aspergillus, Cerebellum, Voriconazole, Neurosurgical resection

Introduction

Aspergillus abscesses are due to infection of cavities by fungi of the genus Aspergillus. Such infection is extremely rare in the cerebellum. Most cases are solitary. Here, we report a first histopathology-proven case of multiple Aspergillus cerebellar abscesses in a 46-year-old female and discuss the possible causes in the development of Aspergillus abscesses.

Case report

A 46-year-old female patient with chronic otitis media with cholesteatoma underwent a mastoidectomy in May 2009. In April, 2010, she was referred to our department with headache and cerebellar signs. At that time, magnetic resonance imaging (MRI) of the brain showed a ring-enhancing lesion in the right cerebellum. Symptoms were progressively worsening despite the use of antibiotics. Hence, she underwent a suboccipital craniectomy to remove the entire lesion containing yellow pus. Pathological examination revealed chronic inflammation with a pyogenic abscess. The diagnosis of otogenic cerebellar abscess was made. The patient continued to receive antibiotics for 6 weeks due to persistent high fever. After a symptom-free interval of 5 months, she presented with walking instability, fever, external otitis and severe headache. She was again admitted to our department. Inflammation parameters (erythrocyte sedimentation rate (ESR), C-reactive protein (CRP) level and white cell count (WBC)) were abnormally high. MRI revealed multiple oval-shaped contrast-enhanced lesions with irregular thick peripheral enhancement which were hypointense in T1-weighted images and hyperintense in T2-weighted images in the right cerebellum. The lumbar-puncture cerebrospinal fluid pressure was high: 400 mmH₂O. The WBC was 112×10⁶/L, protein was 43.6 mg/dL and Pandy's test was positive. Initially, a diagnosis of pyogenic abscess was made according to medical history. Unfortunately, her symptoms did not resolve and her fever persisted after 2 months of intravenous administration of antibiotics. Hence, a second suboccipital craniectomy had to be done for subtotal resection of the mass. Histopathological examination demonstrated the branching septate hyphae of *Aspergillus*. The culture from the pus revealed infection by *Aspergillus* *fumigatus*. Voriconazole (VRC) therapy (400 mg/day) started immediately after surgery. During follow-up for 5 months, the residual lesions were seen to shrink under MRI. She had dysphagia and was choking on drinking water; a nasogastric tube was a helpful and necessary tool for her. VRC therapy (p.o.) was maintained for several months.

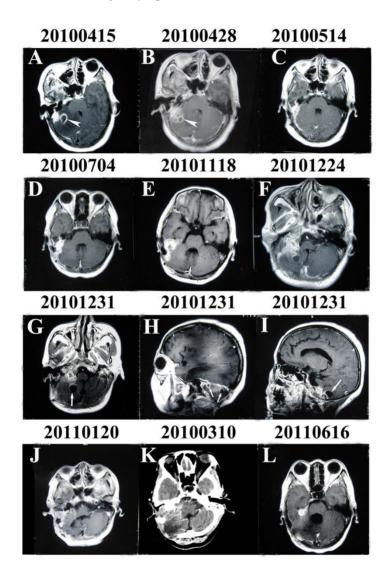

Figure I Enhanced MRI and CT of the brain through the entire course of the illness. (A) and (B) Enhanced MRI showing a ring-enhancing lesion in the right cerebellum suggesting an otogenic pyogenic abscess (arrowhead). (G), (H) and (I) Enhanced MRI showing multiple oval-shaped contrast-enhanced lesions (arrow) with irregular thick peripheral enhancement which were hypointense in T1-weighted images and hyperintense in T2-weighted images and which occupied the right cerebellum.

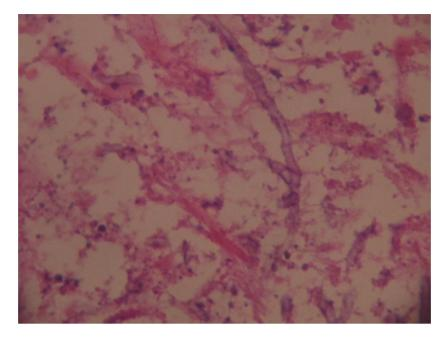

Figure 2 Histopathology photomicrograph. The cerebellar lesion shows the typical branching septate hyphae of Aspergillus.

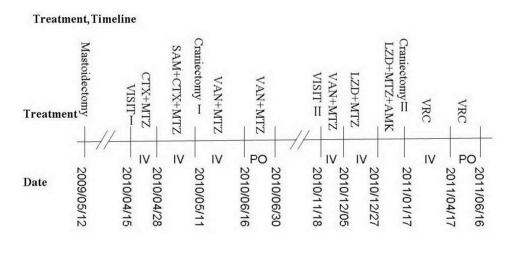

Figure 3 Time-course of the entire illness.

Discussion

Aspergillus in the central nervous system (CNS) is a rare occurrence in immunocompetent hosts. However, it is associated with a very poor prognosis and high mortality (88–99%) ^{1,2}. Aspergillus spores have a predilection for the anterior and middle cranial fossa^{3,4}. Aspergillus abscesses in the cerebellum are extremely rare, and only a few cases of purely cerebellar aspergillosis have been reported^{5,6,7,8}. Most cases are solitary. Our case was the first histopathology-proven case of multiple cerebellar abscesses caused by Aspergillus. This case suggests that Asper-

gillus abscesses should be one of the differential diagnoses of patients with multiple cerebellar lesions.

The modes by which *Aspergillus* spreads to the CNS are hematogenous, direct, or as a primary intracranial lesion⁹. The etiology in our case was unknown but there were three possible causes. Firstly, the importance of otogenic infection in causing cerebellar abscess is undisputed. *Aspergillus* spores are commensal in the external auditory canal¹⁰. Parize et al.¹¹ reported that *Aspergillus* can spread from the external auditory canal to adjacent anatomical structures. Kim et al.¹² reported one case of cerebral aspergillosis after radical mastoidectomy and labyrinthectomy for chronic *Aspergillus* otitis media. In our patient, *Asper-* gillus invasion into the cerebellum would have been aided by the lack of mastoid after mastoidectomy. Furthermore, multiple abscesses were located near the mastoid area, suggesting an otogenic mode of spread. Secondly, there have been some reports about direct inoculation after iatrogenic neurosurgical procedures^{12,13}. Endo et al.¹⁴ reported a case of Aspergillus parasellar abscesses after transsphenoidal surgery and radiosurgery. The stress of surgery may also be contributory factor for fungal growth¹⁰. Hence, we cannot exclude the possibility that Aspergillus contamination occurred during the first craniectomy. According to the first pathological examination, some broad-spectrum antibiotics (vancomycin (VAN), metronidazole (MTZ) and linezolid (LZD) were used for >3 months. Long-term (even indiscriminate) use of antibiotics between the two craniectomies in our patient resulted in depressed immune responses. As previously reported13,15, such depressed immune responses may have an important role in the increased incidence of previously rare clinical events. Mylonakis et al.¹⁶ suggested that the use of broad-spectrum antibiotics for \geq 3 months could be a predisposing factor for CNS aspergillosis. This indicated that antibiotic abuse may be a possible predisposing factor for multiple Aspergillus cerebellar abscesses.

The management of cerebral fungal abscesses is controversial¹⁷. There has been only a few case reports detailing survival in such scenarios. Some authors suggest that patients with Aspergillus abscesses would benefit from resection combined with administration of antifungal drugs^{18,19}. Resection might be effective in patients with a focal CNS aspergillosis lesion; one study stated that mortality can be reduced from 64% to 39% in such circumstances²⁰. Some authors state that surgical biopsy as a routine procedure can help in the early diagnosis of, and early intervention in, Aspergillus abscesses²¹. Conversely, Aspergillus abscess can be managed by antifungal drugs provided the organism is known, the size of the abscess is small, and the source of the infection has been located. However, antifungal therapy alone of CNS aspergillosis has revealed disappointing results, with mortality >90% in most series¹⁸. The most probable reason for such outcomes is poor penetration by antifungal drugs into the CNS. One exception to this rule is the novel antifungal drug, VRC^{22,23}. A large randomized study demonstrated that VRC offered greater benefit over amphotericin B as the mainstay of therapy for aspergillosis²⁴. Our patient was treated with VRC immediately after resection, which led to a favorable outcome. Based on reports from the literature^{20,25,26} and our patient, we believe that there is a trend towards a better prognosis for multiple cerebellar As*pergillus* abscesses due to a combination of resection and VRC therapy.

In summary, we illustrated a case of aspergillosis that was unique in three respects. First, multiple *Aspergillus* abscesses were located in the cerebellum of an immunocompetent subject. This finding highlights the importance of being alert to such infections in immunosuppressed and immunocompetent patients. Second, the cause of aspergillosis in our patient was not elucidated, but could have been due to otogenic invasion, iatrogenic introduction by a primary craniectomy, or indiscriminate use of antibiotics. Third, good outcome was achieved by treatment with a combination of resection and VRC administration in this otherwise fatal disease.

Conflict of Interest

The authors have declared that no conflict of interest exists.

References

- Berenguer J, Munoz P, Parras F, et al. Treatment of deep mycoses with liposomal amphotericin B. Eur J Clin Microbiol Infect Dis. 1994; 13: 504-7.
- Sessa A, Meroni M, Battini G, et al. Nosocomial outbreak of Aspergillus fumigatus infection among patients in a renal unit. Nephrol Dial Transplant. 1996; 11: 1322-4.
- Dubey A., Patwardhan RV, Sampth S, et al. Intracranial fungal granuloma: analysis of 40 patients and review of the literature. Surg Neurol. 2005; 63:254-60.
- Satoh H, Uozumi T, Kiya K, et al. Invasive aspergilloma of the frontal base causing internal carotid artery occlusion. Surg Neurol. 1995; 44: 483-8.
- Erdogan E, Beyzadeoglu M, Arpaci F, et al. Cerebellar aspergillosis: Case report and literature review. Neurosurgery. 2002; 50: 874–7.
- Marappan K, Deiveegan K, Balasubramanian D, et al. Fungal cerebellar tonsillar abscess as a cause of quadriparesis. Neurol India. 2007; 55: 311-2.
- Mathews MS, Chandy MJ. Cerebellar granuloma caused by aspergillus fumigatus: First report from India. Trans R Soc Trop Med Hyg. 1995; 89:83–4.
- Mohindra S, Gupta R, Mohindra S, et al. Cerebellar aspergillosis in an infant: case report. Neurosurgery. 2006; 58(3):E587.
- 9. Alapatt JP, Kutty RK, Gopi PP, et al. Middle and posterior fossa aspergilloma. Surg Neurol. 2006; 66: 75-7.
- Nadkarni TD, Desai KI, Muzumdar D, et al. Ischaemic complications after surgical resection of intracranial aspergilloma. J Clin Neurosci. 2003; 10(4):500-2.
- Parize P, Chandesris MO, Lanternier F, et al. Antifungal therapy of Aspergillus invasive otitis externa: efficacy of voriconazole and review. Antimicrob Agents Chemother. 2009; 53(3):1048-53.
- Kim DG, Hong SC, Kim HJ, et al. Cerebral aspergillosis in immunologically competent patients. Surg Neurol. 1993;40(4):326-31.
- Galassi E, Pozzati E, Poppi M, et al. Cerebral aspergillosis following intracranial surgery. Case report. J Neurosurg. 1978; 49(2):308-11.
- Endo T, Numagami Y, Jokura H, et al. Aspergillus parasellar abscess mimicking radiation-induced neuropathy. Case report. Surg Neurol. 2001; 56(3):195-200.

- Rhine WD, Arvin AM, Stevenson DK. Neonatal aspergillosis. A case report and review of the literature. Clin Pediatr (Phila). 1986; 25(8):400-3.
- Mylonakis E, Paliou M, Sax PE, et al. Central nervous system aspergillosis in patients with human immunodeficiency virus infection. Report of 6 cases and review. Medicine(Baltimore). 2000; 79: 269-80.
- Guppy KH, Thomas C, Thomas K, et al. Cerebral fungal infections in the immunocompromised host: a literature review and a new pathogen--Chaetomium atrobrunneum: case report. Neurosurgery. 1998; 43: 1463-9.
- Lin SJ, Schranz J, Teutsch SM. Aspergillosis case-fatality rate: systematic review of the literature. Clin Infect Dis. 2001; 32: 358-66.
- Coleman JM, Hogg GG, Rosenfeld JV, et al. Invasive central nervous system aspergillosis: cure with liposomal amphotericin B, itraconazole, and radical surgery--case report and review of the literature. Neurosurgery. 1995; 36: 858-63.
- Young RF, Gade G, Grinnell V. Surgical treatment for fungal infections in the central nervous system. J Neurosurg. 1985; 63: 371-81.
- Liu W, Chen H, Cai B, et al. Successful treatment of sellar aspergillus abscess. J Clin Neurosci. 2010; 17:1587-9.
- Lutsar I, Roffey S, Troke P. Voriconazole concentrations in the cerebrospinal fluid and brain tissue of guinea pigs and immunocompromised patients. Clin Infect Dis. 2003; 37: 728–32.
- Schwartz S, Ruhnke M, Ribaud P, et al. Improved outcome in central nervous system aspergillosis, using voriconazole treatment. Blood. 2005; 106: 2641-5.
- 24. Walsh TJ, Pappas P, Winston DJ, et al. Voriconazole compared with liposomal amphotericin B for empirical antifungal therapy in patients with neutropenia and persistent fever. N Engl J Med. 2002; 346: 225-34.
- 25. Goodman ML, Coffey RJ. Stereotactic drainage of Aspergillus brain abscess with long-term survival: case report and review. Neurosurgery. 1989; 24: 96-9.
- Marinovic T, Skrlin J, Vilendecic M, et al. Multiple Aspergillus brain abscesses in immuno-competent patient with severe cranio-facial trauma. Acta Neurochir. 2007; 149: 629-32.